

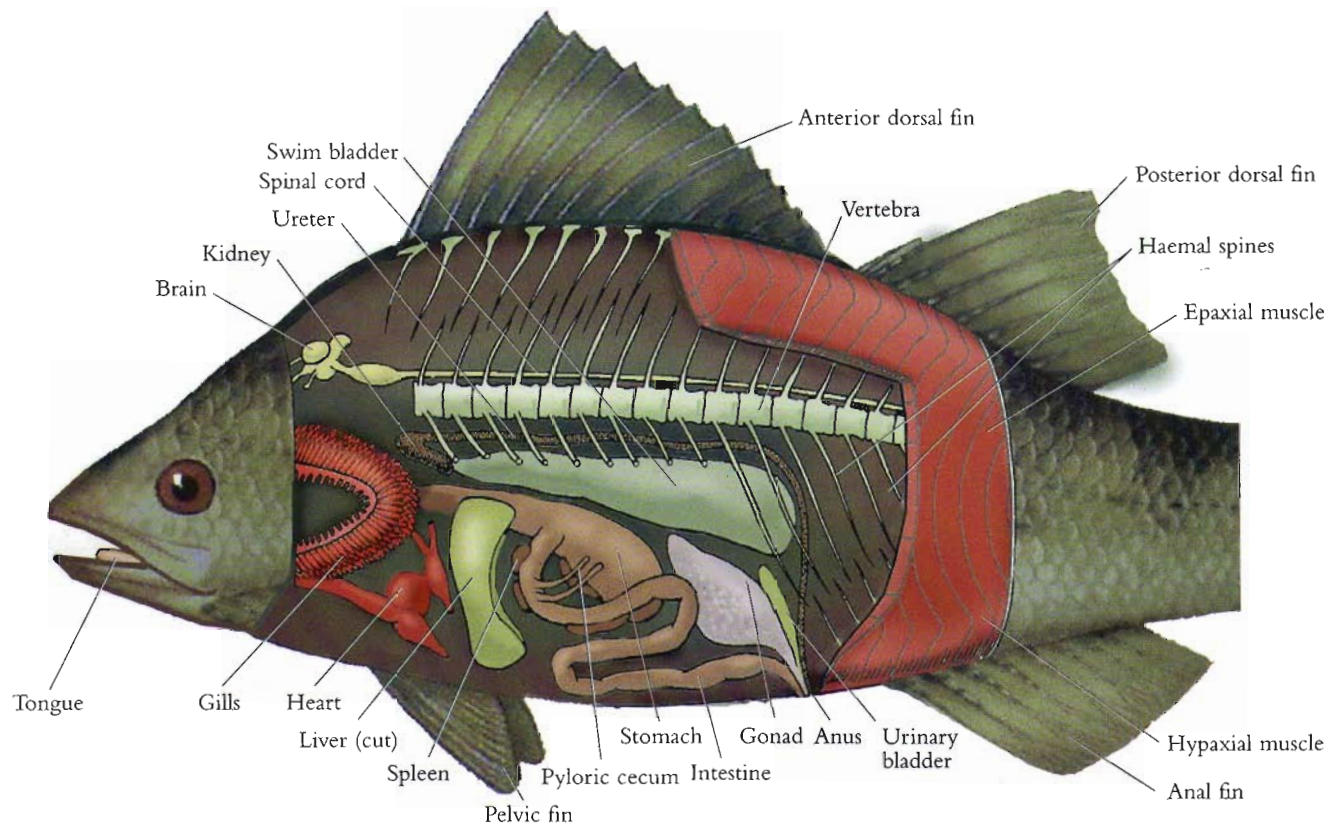


Figure 13.27 Anatomy of a perch.

Figure 13.28 Viscera of a perch.

- | | | |
|--------------------|--------------------|---------------|
| 1. Epaxial muscles | 6. Pyloric cecum | 11. Anus |
| 2. Ribs | 7. Vertebrae | 12. Intestine |
| 3. Gill | 8. Swim bladder | 13. Stomach |
| 4. Liver (cut) | 9. Urinary bladder | |
| 5. Heart | 10. Gonad | |